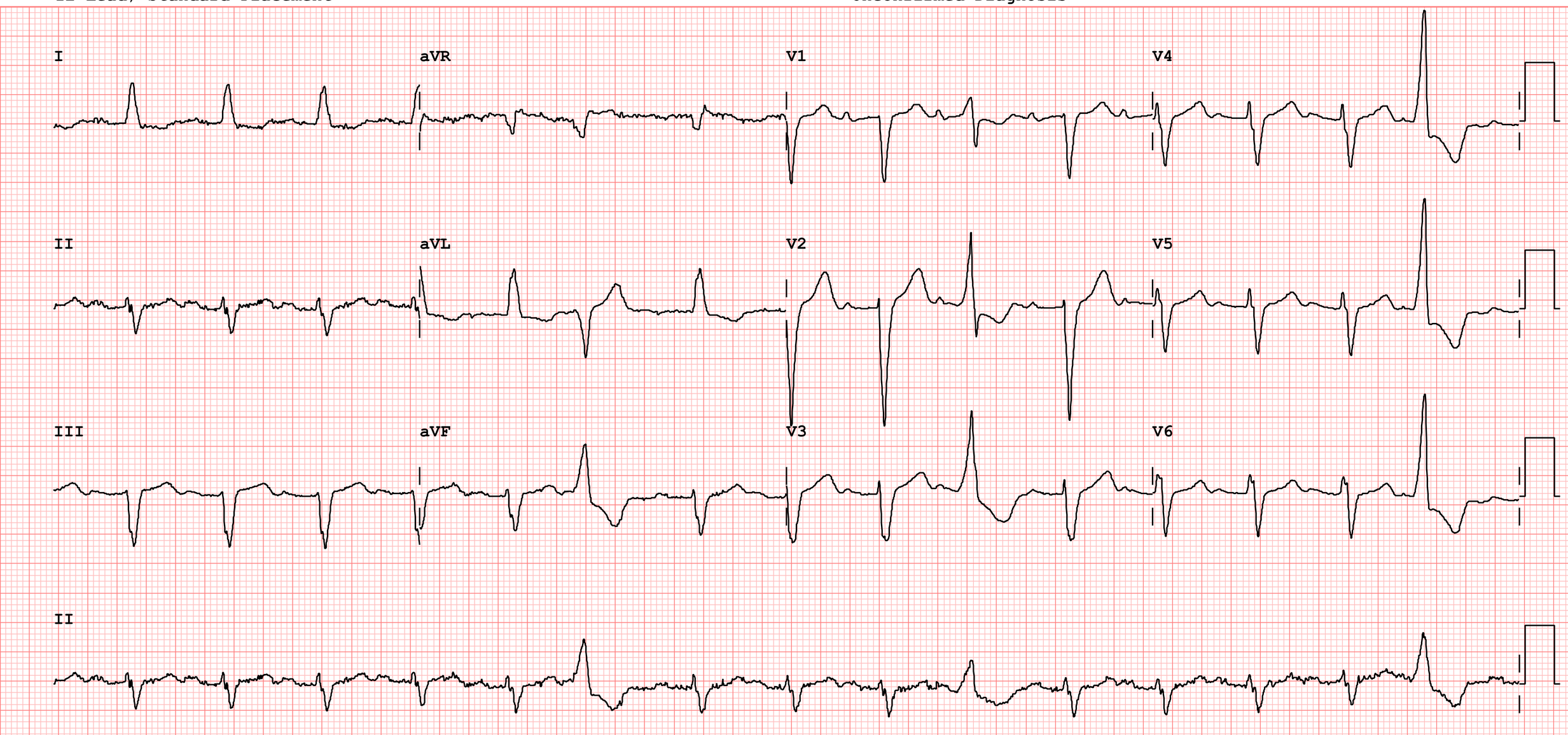
SUNKARI VINILKUMAR 31/10/2021 11:26:46

40 Years Male SRINIVASA HEART CENTRE,HNK,WGL.

Rate	94	. SINUS RHYTHM	normal P axis, V-rate 50- 99
RR	638	. MULTIFORM VENTRICULAR PREMATURE COMPLEXES	short R-R, variable morphology
PR	222	. PROLONGED PR INTERVAL	PR >205, V-rate 91-120
QRSD	133	. LEFT BUNDLE BRANCH BLOCK	QRSd>120, broad/notched R
QT	391		
QTcB	490		
QTcF	454		
--AXIS--			
P	55		
QRS	-45		
T	125		

- ABNORMAL ECG -

12 Lead; Standard Placement Unconfirmed Diagnosis



Device: Speed: 25 mm/sec Limb: 10 mm/mV Chest: 10.0 mm/mV F 60~ 0.15-150 Hz 100B CL P?